

www.nuclearmd.com

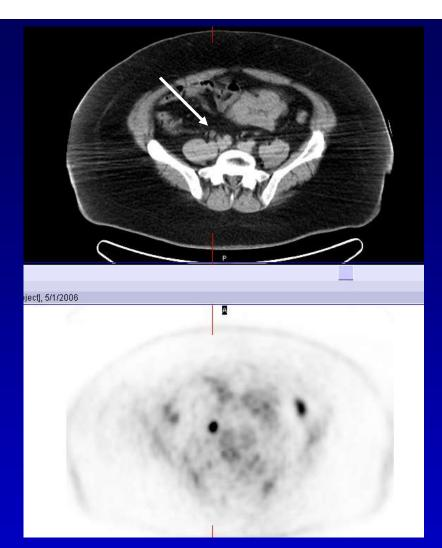

Case 122

Focal hypermetabolism seen in the right lower abdomen mimics metastatic adenopathy on the PET images. CT correlation shows focal dilatation of the ureter and urine stasis was identified as the cause of this finding. Colonic activity was thought to be physiologic.